## Prevention and Treatment of Mpox

July 2025

GUIDELINES PROGRAM

Figure 1: Stages of Mpox Lesions [a,b]



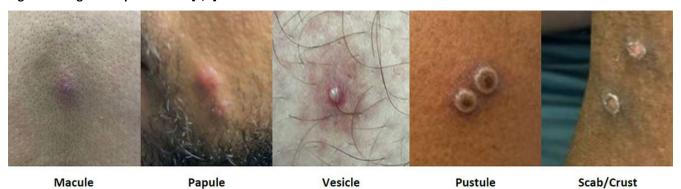

## Notes:

- a. Photographs collected by the authors with patient consent.
- b. See also Centers for Disease Control and Prevention Mpox > Clinical Features of Mpox.