



Prevention and Treatment of Mpox

May 2024

Figure 1: Stages of Mpox Lesions



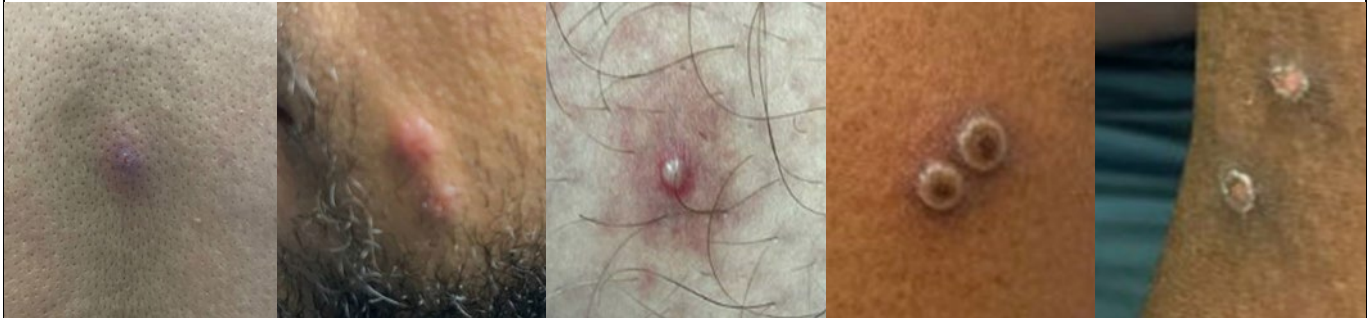

Macule

Papule

Vesicle

Pustule

Scab/Crust

Notes:

- a. Photographs collected by the authors with patient consent.
- b. See also Centers for Disease Control and Prevention [Mpox > Clinical Recognition](#).